

Midfoot fractures case presentations

K Gallagher

Male pt. involved in
an RTA

Swollen midfoot



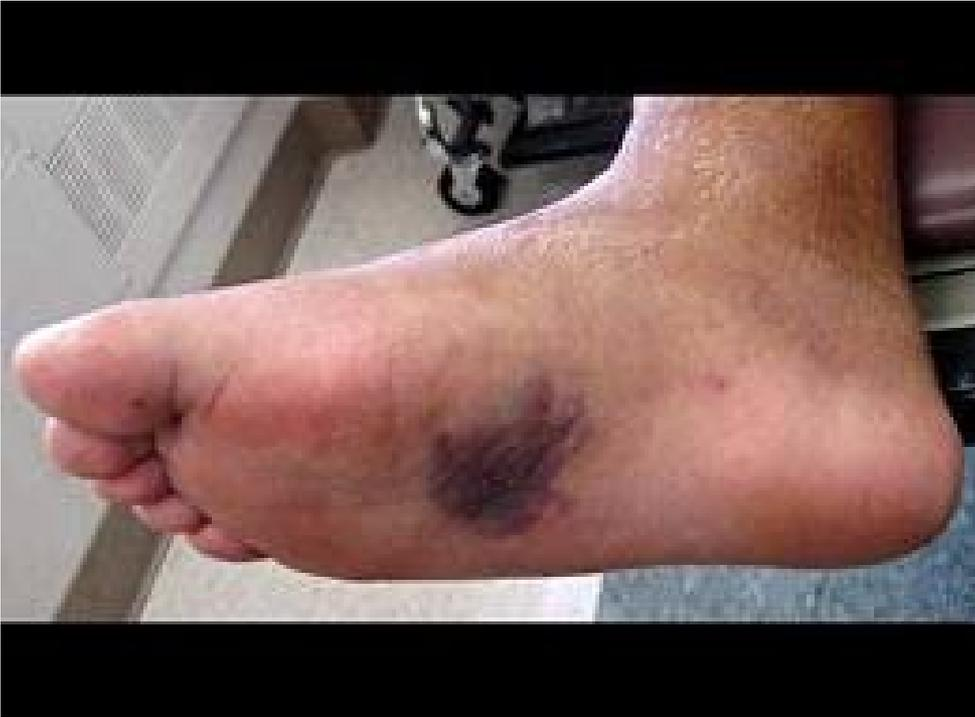

R



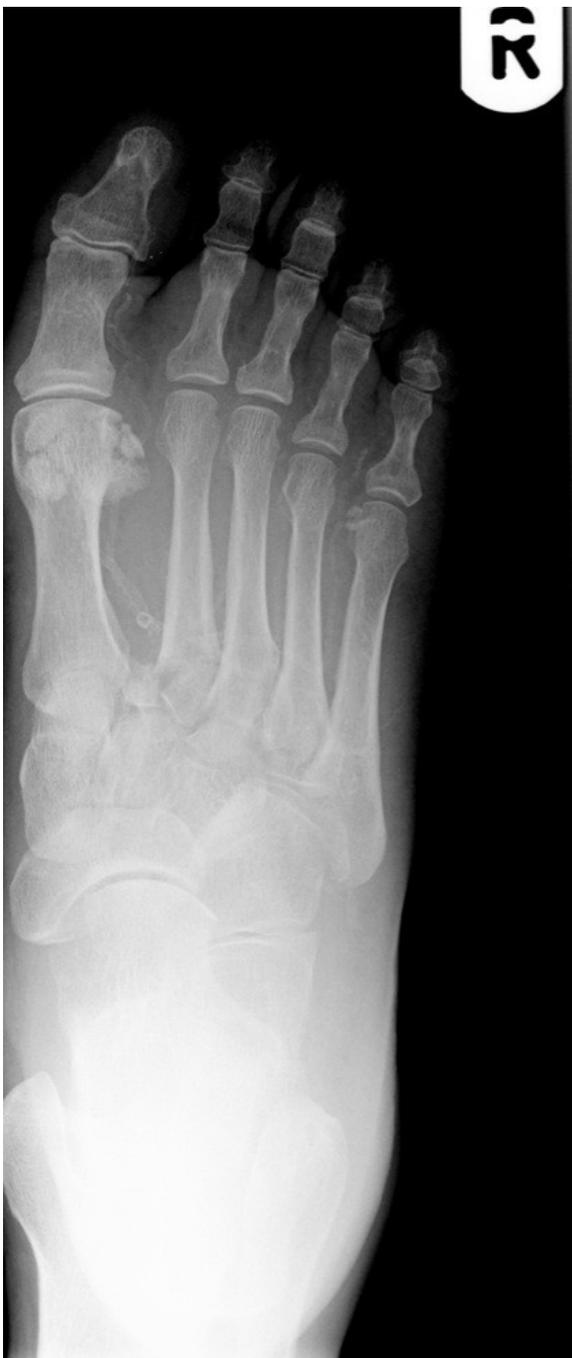

RED DOT



